BRAIN SCANS



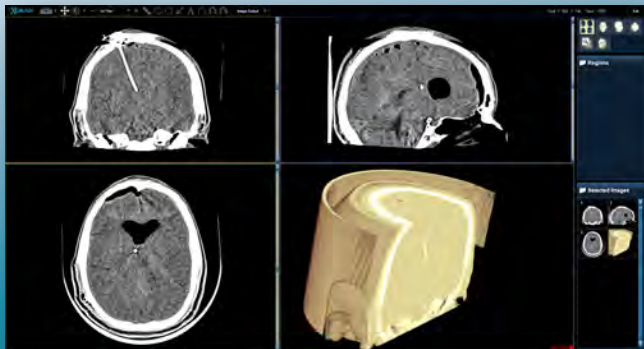

Evacuated Subdural



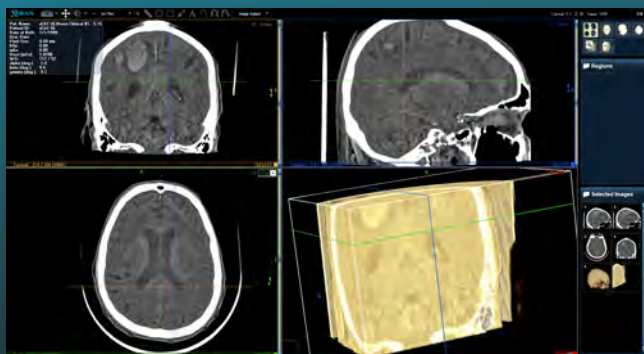

Resolving Intracerebral



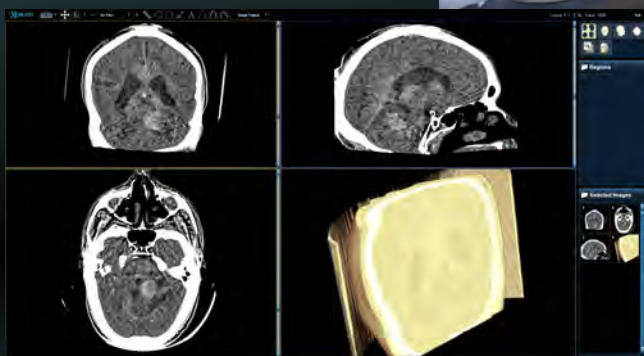

Posterior Fossa



* Scan images identified by
Dr. David Sarment, DDC, MS



Truly Mobile iCT for Neurosurgery and Critical Care



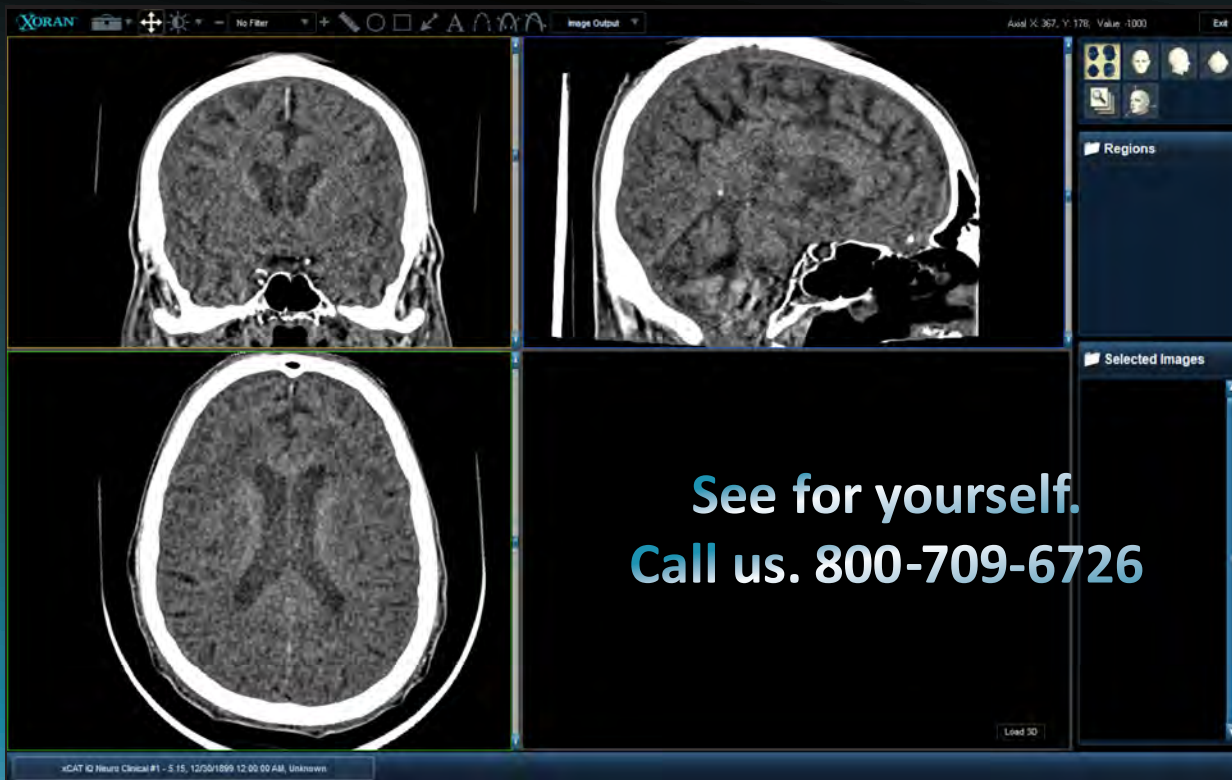

B
R
A
I
N
S
C
A
N
S



800.709.6726 / xorantech.com